

University of Groningen

Acute Endovascular Treatment of Patients With Ischemic Stroke From Intracranial Large Vessel Occlusion and Extracranial Carotid Dissection

MR CLEAN Investigators; Compagne, Kars C. J.; Goldhoorn, R. B.; Uyttenboogaart, Maarten; van Oostenbrugge, Robert J.; van Zwam, Wim H.; van Doormaal, Pieter J.; Dippel, Diederik W. J.; van der Lugt, Aad; Emmer, Bart J.

Published in:
Frontiers in Neurology

DOI:
[10.3389/fneur.2019.00102](https://doi.org/10.3389/fneur.2019.00102)

IMPORTANT NOTE: You are advised to consult the publisher's version (publisher's PDF) if you wish to cite from it. Please check the document version below.

Document Version
Publisher's PDF, also known as Version of record

Publication date:
2019

[Link to publication in University of Groningen/UMCG research database](#)

Citation for published version (APA):

MR CLEAN Investigators, Compagne, K. C. J., Goldhoorn, R. B., Uyttenboogaart, M., van Oostenbrugge, R. J., van Zwam, W. H., ... van Es, A. C. G. M. (2019). Acute Endovascular Treatment of Patients With Ischemic Stroke From Intracranial Large Vessel Occlusion and Extracranial Carotid Dissection. *Frontiers in Neurology*, 10, 102. [102]. <https://doi.org/10.3389/fneur.2019.00102>

Copyright

Other than for strictly personal use, it is not permitted to download or to forward/distribute the text or part of it without the consent of the author(s) and/or copyright holder(s), unless the work is under an open content license (like Creative Commons).

Take-down policy

If you believe that this document breaches copyright please contact us providing details, and we will remove access to the work immediately and investigate your claim.

Downloaded from the University of Groningen/UMCG research database (Pure): <http://www.rug.nl/research/portal>. For technical reasons the number of authors shown on this cover page is limited to 10 maximum.



Acute Endovascular Treatment of Patients With Ischemic Stroke From Intracranial Large Vessel Occlusion and Extracranial Carotid Dissection

Kars C. J. Compagne^{1,2*}, R. B. Goldhoorn³, Maarten Uyttenboogaart^{4,5}, Robert J. van Oostenbrugge^{3,6}, Wim H. van Zwam^{6,7}, Pieter J. van Doormaal¹, Diederik W. J. Dippel², Aad van der Lugt¹, Bart J. Emmer⁸, Adriaan C. G. M. van Es¹ and the MR CLEAN investigators[†]

OPEN ACCESS

Edited by:

Daniel Behme,
University Medical Center Göttingen,
Germany

Reviewed by:

Alejandro Bustamante,
Hospital Universitari Vall d'Hebron,
Spain
Hans Henkes,
Klinikum Stuttgart, Germany

*Correspondence:

Kars C. J. Compagne
c.compagne@erasmusmc.nl

[†]MR CLEAN Registry investigators are listed in the

Supplementary Material

Specialty section:

This article was submitted to
Stroke,
a section of the journal
Frontiers in Neurology

Received: 11 October 2018

Accepted: 25 January 2019

Published: 19 February 2019

Citation:

Compagne KCJ, Goldhoorn RB, Uyttenboogaart M, van Oostenbrugge RJ, van Zwam WH, van Doormaal PJ, Dippel DWJ, van der Lugt A, Emmer BJ, van Es ACGM and the MR CLEAN investigators (2019) Acute Endovascular Treatment of Patients With Ischemic Stroke From Intracranial Large Vessel Occlusion and Extracranial Carotid Dissection. *Front. Neurol.* 10:102. doi: 10.3389/fneur.2019.00102

¹ Department of Radiology and Nuclear Medicine, Erasmus MC, University Medical Center, Rotterdam, Netherlands,

² Department of Neurology, Erasmus MC, University Medical Center, Rotterdam, Netherlands, ³ Department of Neurology, Maastricht University Medical Center, Maastricht, Netherlands, ⁴ Department of Neurology, University Medical Center Groningen, University of Groningen, Groningen, Netherlands, ⁵ Department of Radiology, University Medical Center Groningen, University of Groningen, Groningen, Netherlands, ⁶ Cardiovascular Research Institute Maastricht, Maastricht, Netherlands, ⁷ Department of Radiology, Maastricht University Medical Center, Maastricht, Netherlands, ⁸ Department of Radiology, Amsterdam University Medical Center, Amsterdam, Netherlands

Introduction: Carotid artery dissection (CAD) and atherosclerotic carotid artery occlusion (ACAO) are major causes of a tandem occlusion in patients with intracranial large vessel occlusion (LVO). Presence of tandem occlusions may hamper intracranial access and potentially increases the risk of procedural complications of endovascular treatment (EVT). Our aim was to assess neurological, functional and technical outcome and complications of EVT for intracranial LVO in patients with CAD in comparison to patients with ACAO and to patients without CAD or ACAO.

Methods: We analyzed data of the MR CLEAN trial intervention arm and MR CLEAN Registry, acquired in 16 Dutch EVT-centers. Primary outcome was the change in stroke severity by comparing the National Institute of Health Stroke Scale (NIHSS) score at 24–48 h after treatment vs. baseline. Secondary outcomes included reperfusion rate and symptomatic intracranial hemorrhage (sICH). We compared outcomes and complications between patients with CAD vs. patients with ACAO and patients without CAD or ACAO.

Results: In total, we identified 74 (4.7%) patients with CAD, 92 (5.9%) patients with ACAO and 1398 (89.4%) patients without CAD or ACAO. Neurological improvement at short-term after EVT in patients with CAD was significantly better compared to ACAO (resp. mean -5 vs. mean -1 NIHSS point; $p = 0.03$) and did not differ compared to patients without CAD or ACAO (-4 NIHSS points; $p = 0.62$). Rates of successful reperfusion in patients with CAD (47%) was comparable to patients with ACAO (47%; $p = 1.00$), but was less often achieved compared to patients without CAD or ACAO (58%; $p = 0.08$). Occurrence of sICH did not differ significantly between CAD patients (5%) and ACAO (11%; $p = 0.33$) or without CAD/ACAO (6%; $p = 1.00$).

Conclusion: EVT in patients with intracranial LVO due to CAD results in neurological improvement comparable to patients without tandem occlusions. Therefore, carotid artery dissection by itself should not be a contraindication for endovascular treatment in stroke patients with intracranial large vessel occlusion. Although more challenging endovascular procedures are to be suspected in both patients with CAD or ACAO, accurate distinction between CAD and ACAO might influence clinical decision making as better clinical outcome can be expected in patients with CAD.

Keywords: ischemic stroke, carotid dissection, endovascular treatment, tandem lesion, thrombectomy

INTRODUCTION

In approximately a quarter of all patients with ischemic stroke due to large vessel occlusion (LVO), ipsilateral extracranial internal carotid artery (ICA) occlusion is accompanying the intracranial LVO. This phenomenon is known as tandem occlusion (1). Major causes of tandem occlusion are carotid artery dissection (CAD) and atherosclerotic carotid artery occlusion (ACAO) (2–4). During endovascular treatment (EVT) of ischemic stroke, the presence of an extracranial tandem occlusion may constitute a challenge to the neuro-interventionist as the obstructed internal carotid artery might hamper access to the intracranial target occlusion and potentially increases the risk of procedural complications of endovascular treatment (EVT). Furthermore, an additional reconstruction of a dissected ICA with a collapse of the true lumen is more challenging than a straightforward embolic intracranial occlusion.

A meta-analysis of individual patient data of five pivotal EVT trials showed similar treatment effects in patients with and without tandem lesions, although no stratification was performed for the type of tandem lesion (5). However, differences between CAD and ACAO with regard to clinical outcome after EVT have been suggested. A *post-hoc* analysis of the MR CLEAN trial regarding type of tandem lesion found a strong treatment effect in patients with CAD and no treatment effect in patients with ACAO despite the small number of included patients with CAD (6). On the other hand, in a recent observational study, no differences in outcomes were observed in EVT-treated patients with CAD compared to patients with severe atherosclerotic stenosis or occlusion although patients with CAD were younger and had less cardiovascular risk factors (7).

The evidence for a benefit of EVT in patients suffering from concomitant ipsilateral CAD is still scarce (8). On the one hand, good clinical outcome can be expected in patients with CAD due to the lower age and the lower prevalence of cardiovascular risk factors found in this patient group. On the other hand, it could be suggested that clinical outcome after EVT and interventional aspects in patients with CAD are comparable to outcomes in patients with ACAO as successful reperfusion rates may be lower and procedure times longer than in patients without a tandem lesion. Furthermore, CAD is known to be a source of emboli that can lead to re-occlusion or occlusion of a different vascular territory after initial successful recanalization. This may result in poorer clinical outcome in patients with successful reperfusion compared to patients without any extracranial carotid occlusion

(9). The aim of this study was to assess neurological, functional and technical outcome, as well as safety, after EVT for intracranial LVO in patients with CAD. Comparisons will be made with patients with ACAO and patients without CAD or ACAO.

METHODS

Patients

We studied patients who were included in the MR CLEAN trial or MR CLEAN Registry.

The multicenter randomized MR CLEAN trial consisted of 500 ischemic stroke patients with a NIHSS score of 2 points or more. After confirmation of a proximal intracranial occlusion of the anterior circulation on radiographic imaging, patients were randomized for EVT plus usual care (intervention group) or usual care only (control group) (10). For the current study, only patients randomized in the intervention group were included. Written informed consent before randomization was provided by all patients or their legal representatives. The study protocol was approved by a central medical ethics committee and the research board of each participating center.

The MR CLEAN Registry is an ongoing observational cohort study of consecutive patients with acute ischemic stroke undergoing EVT in the Netherlands (11). Enrollment of patients started directly after the last inclusion in the MR CLEAN trial on March 16, 2014. EVT consisted of mechanical thrombectomy and/or aspiration whether or not combined with arterial delivery of a thrombolytic agent. The exact choice of procedure was left to the discretion of the interventionist. Included patients in the current study were treated between March 16, 2014 and June 15, 2016. In order to create a study population comparable to the MR CLEAN trial, patients from the MR CLEAN Registry were included in our study when they were 18 years or older and had undergone EVT for acute ischemic stroke in one of the 16 MR CLEAN centers. The MR CLEAN Registry was approved by the ethics committee of the Erasmus University MC, Rotterdam, The Netherlands and permission to carry out the study as a registry was granted. With this approval it was approved by the research board of each participating center. At UMC Utrecht, approval for the study has been obtained from their own research board and ethics committee.

In our study, patients with CAD at the symptomatic side of ischemic stroke were compared to patients with ACAO to evaluate the relevance of distinguishing different type of

extracranial carotid occlusions, and to patients without CAD or ACAO to evaluate the beneficial effects of EVT in patients with CAD.

Imaging

Assessment of extracranial carotid artery on digital subtraction angiography (DSA) imaging was performed by an imaging core lab of neuro-interventionists who were unaware of clinical characteristics and clinical outcomes. CAD was assessed on computed tomography angiography (CTA) and digital subtraction angiography (DSA) and defined as follows: a double lumen contour with a narrow eccentric true lumen (string sign), periluminal hematoma and/or widening of the carotid artery (pseudo-aneurysm). The carotid bulb is spared and the dissection stops at the skull base. ACAO was defined as an occluded internal carotid artery with no contrast filling at the level of the carotid bulb with sign of atherosclerotic disease (calcifications). The possibility of a pseudo-occlusions caused by hampering of flow due to distal occlusions was excluded. Pseudo-occlusions were defined as a gradual decay in contrast filling in the ICA and a patent carotid bulb. Furthermore, the core lab evaluated the Alberta Stroke Program Early CT Score (ASPECTS) on baseline non-contrast CT (NCCT), occluded arterial segment and collateral grade score on baseline CTA, recanalization grades by the modified Thrombolysis In Cerebral Infarction (mTICI) on DSA, and presence of intracranial hemorrhage on follow up NCCT (12–14).

Outcomes

Primary outcome was the change in stroke severity at short-term by comparing the National Institute of Health Stroke Scale (NIHSS) score at 24–48 h after treatment vs. baseline (delta-NIHSS). A negative delta-NIHSS indicates a neurological improvement while a positive value indicates a neurological decline at follow-up. Delta-NIHSS was chosen as primary outcome for the following reasons (a) lack of a control group of patients with LVO in whom EVT was not performed; and (b) baseline differences between the treatment groups which could result in frailer persons in one group with a subsequent effect on midterm functional outcomes. Secondary outcomes were NIHSS at 24 h, functional outcome at 3 months assessed with the modified Rankin Scale score (mRS), technical success parameters, and safety parameters.

Technical aspects of interventional procedure were evaluated regarding duration of procedure (groin puncture to closure of puncture site), recanalization status (mTICI score), and occurrence new clots in a different vascular territory. Complete DSA runs including anteroposterior and lateral views were required to reach a mTICI score of 2B or higher. Missing lateral views automatically resulted in a maximum possible mTICI score of 2A. Successful reperfusion was considered when mTICI 2B or higher was achieved. In addition, impact of reperfusion grade on functional outcome was studied.

Safety measures included progression of ischemic stroke and symptomatic intracranial hemorrhage (sICH). Ischemic stroke progression was defined as neurological deterioration of at least 4 points on the NIHSS, in which an intracranial

hemorrhage was excluded as the cause of the deterioration with CT. ICH was considered symptomatic if the patient had died or had deteriorated neurologically (a decline of at least 4 points on the NIHSS), and the hemorrhage was related to the clinical deterioration (according to Heidelberg criteria). Both complications were evaluated by the complication committee consisting of two vascular neurologists and one neuroradiologist (15).

Statistical Analysis

Baseline characteristics were presented as frequencies, mean with standard deviation or median and interquartile ranges (IQR). Intergroup differences were assessed with Fisher's exact test for categorical data and Mann-Whitney U test for continuous data. To evaluate the primary outcome, we assessed the neurological improvement by subtracting NIHSS at baseline from NIHSS at follow-up and tested within patient differences with a paired Wilcoxon signed rank test.

Neurological improvement in patients with CAD compared to patients with ACAO and to patient without CAD or ACAO was evaluated with linear regression analysis with NIHSS at follow up as outcome with adjustments for age, sex, NIHSS baseline, time from stroke onset to groin puncture, intravenous thrombolysis (IVT), location of intracranial occlusion, and collateral status. The functional outcome (mRS score) at long-term follow-up between the groups were expressed as an adjusted common odds ratio (acOR) with 95% confidence interval (95%CI) obtained from ordinal logistic regression with adjustments for age, sex, NIHSS baseline, time from stroke onset to groin puncture, intravenous thrombolysis (IVT), location of intracranial occlusion, and collateral status. For outcome regression analyses, multiple imputation techniques were used to provide adjusted, unbiased estimates (16, 17). All analyses were performed with R statistical software (version 3.4.2) and additional packages (rms, tableone, haven, Hmisc, ggplot, and ggpairod).

RESULTS

Of the 233 patients who were allocated to intervention in the MR CLEAN trial, imaging assessment of the extracranial carotid artery was insufficient in 11 patients. In total, 222 patients of the MR CLEAN trial were included in our study. Of the 1,627 patients in the MR CLEAN Registry, 1,342 patients remained, after exclusion of those younger than 18 years of age, had an intracranial occlusion in the posterior circulation, were treated in a non-MR CLEAN trial center, or had insufficient imaging of the extracranial carotid artery. The combined dataset consisted of a total of 1,564 patients (**Figure 1**).

We identified 74 of 1,564 patients (4.7%) with CAD at the symptomatic side of ischemic stroke of which 15/233 (6.4%) patients in the MR CLEAN trial and 59/1,342 (4.4%) patients in the Registry. ACAO at the symptomatic side of stroke was observed in 92 /1,564 patients (5.9%), leaving 1,398/1,564 (89%) patients without CAD or ACAO.



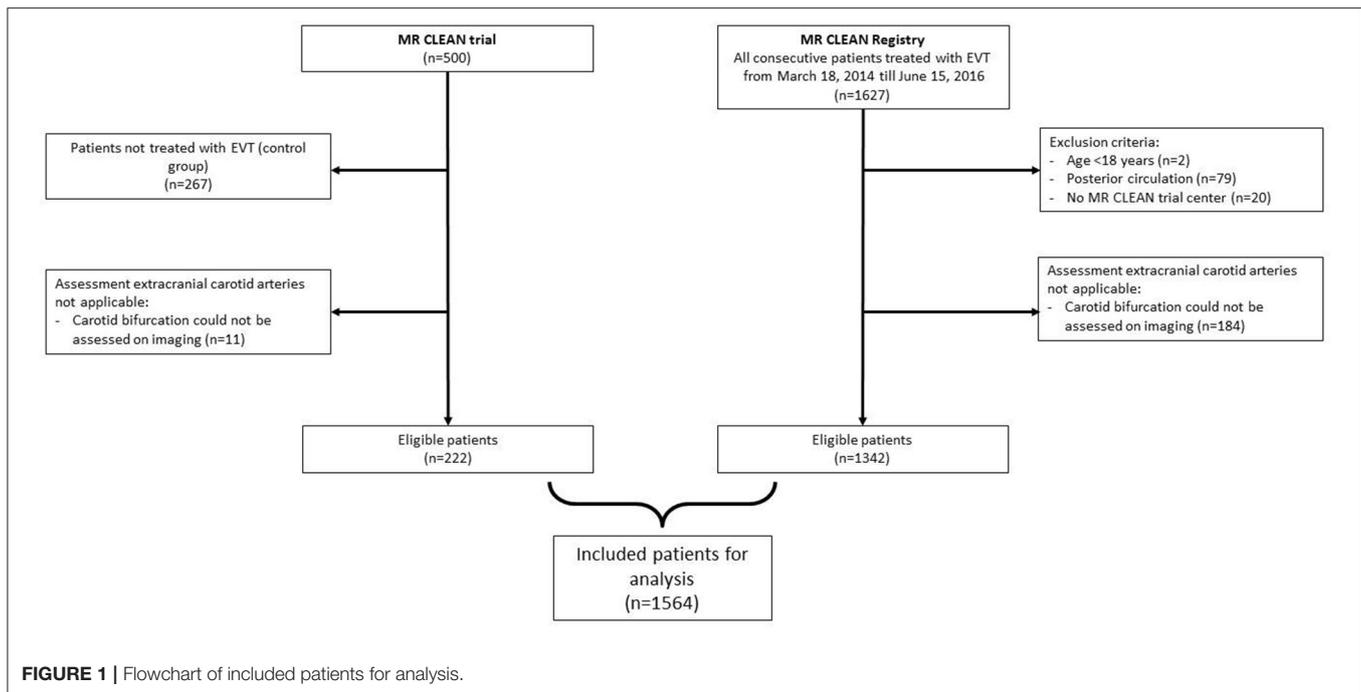

Baseline Patient Characteristics

Compared to patients with ACAO, patients with CAD were significantly younger and had less cardiovascular risk factors (Table 1). Furthermore, location of intracranial occlusion did not differ significantly. In both groups, most intracranial occlusions were found in the M1 segment of the middle cerebral artery (Table 1).

Compared to patients without CAD or ACAO, patients with CAD were more frequently men (resp. 52% vs. 74%; $p < 0.001$), were younger (median age 71 years vs. 52 years; $p < 0.001$) and cardiovascular risk factors or history regarding diabetes mellitus, atrial fibrillation, hypertension, myocardial infarction, and hypercholesterolemia were less frequently present (Table 1). Median NIHSS scores at baseline were 16 in both groups (median 16 vs. 16 points; $p = 0.81$). In both groups, the M1 segment of the middle cerebral artery was the most frequent location of the intracranial occlusion. Patients with CAD more frequently had a distal ICA or carotid terminus (ICA-T) occlusion, while patients without ACAO more often had an M2 occlusion (Table 1). On baseline imaging, patients with CAD had a lower ASPECT scores (median 8 points vs. 9 points; $p = 0.23$) indicating more ischemic changes but this difference was not statistically significant. Duration from stroke onset to groin puncture (median 210 min vs. 235 min; $p = 0.15$) and the administration of IVT (78% vs. 85%; $p = 0.17$) were not statistically different (Table 1).

Primary Outcome

A within-patient comparison showed a significant reduction in NIHSS in patients with CAD (NIHSS -5 ± 7 points; $p < 0.001$), in patient with ACAO (NIHSS -1 ± 9 points; $p < 0.001$) and in patients without CAD or ACAO (NIHSS -4 ± 8 points; $p < 0.001$). In total, we observed a neurological improvement after

EVT (Δ -NIHSS < 0) in 50/70 (71%) patients with CAD, in 46/81 (57%) patients with ACAO and in 866/1,258 (69%) patients without CAD or ACAO (Figure 2).

Outcomes in Patients With CAD vs. Patients With ACAO

Compared to patients who had an extracranial tandem lesion due to ACAO, patients with CAD had a better neurological outcome on the NIHSS after adjustments for baseline parameters (NIHSS points -4.0 [95%CI -7.2 – -0.8]) (Table 2). Functional outcome (mRS) was not significantly better in patients with CAD (acOR 1.72 [95% 0.84–3.50]) (Figure 3). Duration of procedure (resp. median 80 vs. 74 min; $p = 0.35$) and rates of successful reperfusion (resp. 38/81 (47%) vs. 33/70 (47%); $p = 1.00$) were comparable between both groups. In addition, we observed similar impact of reperfusion grade on functional outcome in patients with CAD and ACAO (Table 4).

Outcomes in Patients With CAD vs. Patients Without CAD or ACAO

Neurological improvement on the NIHSS at 24–48 h after EVT in patients with CAD and in patients without CAD or ACAO was similar ($p = 0.62$; Table 2). Also, the 24–48 h NIHSS scores in patients with CAD and patients without CAD or ACAO were similar after adjustment for baseline parameters (NIHSS points 0 [95%CI -2.1 – 2.0]).

Patients with CAD had a better functional outcome (mRS at 90 days) than patients without CAD or ACAO (cOR 1.60 [95%CI 1.07–2.38]). However, after adjustment for the prespecified prognostic factors, this association was no longer significant (acOR 1.00 [95%CI 0.64–1.56]) (Figure 2). The duration of procedure was significantly longer in patients with CAD than in

TABLE 1 | Baseline characteristics of included patients.

	Patients with CAD (n = 74)	Patients with ACAO (n = 92)	Patients without CAD or ACAO (n = 1398)	P-value CAD vs. ACAO	P-value CAD vs. without CAD or ACAO
Sex-male (%)	55 (74.3)	72 (78.3)	727 (52.0)	0.69	<0.001
Age-years (median [IQR])	52 [45–59]	68 [58–77]	71 [60–80]	<0.001	<0.001
Smoking (%)	21 (28.4)	36 (39.6)	313 (22.5)	0.18	0.31
Diabetes mellitus (%)	2 (2.7)	15 (16.7)	228 (16.4)	0.01	0.01
Atrial fibrillation (%)	7 (9.6)	3 (3.3)	344 (24.9)	0.17	0.01
Hypertension (%)	18 (24.3)	38 (41.8)	704 (51.0)	0.03	<0.001
Myocardial infarction (%)	2 (2.7)	12 (13.2)	224 (16.3)	0.04	0.01
Previous stroke (%)	6 (8.3)	7 (7.6)	241 (17.3)	1.00	0.07
Hypocholesteremia (%)	5 (6.8)	19 (21.1)	418 (30.8)	0.02	<0.001
Pre-stroke independence (mRS _{≤2}) (%)	70 (95.9)	90 (98.9)	1221 (88.6)	0.46	0.08
Stroke severity at baseline (NIHSS) (median [IQR]) ^a	16 [12–19]	16 [11–19]	16 [12–20]	0.43	0.81
Location intracranial occlusion (%)				0.42	<0.001
Other	0 (0.0)	0 (0.0)	11 (0.8)		
Intracranial ICA	16 (22.2)	17 (18.7)	46 (3.4)		
ICA-T	25 (34.7)	33 (36.3)	298 (21.9)		
M1	26 (36.1)	39 (42.9)	828 (60.8)		
M2	5 (6.9)	2 (2.2)	178 (13.1)		
ASPECTS score at baseline (median [IQR]) ^b	8 [7–10]	8 [7–9]	9 [7–10]	0.57	0.23
Collateral grading score (%) ^c				0.14	0.36
0	2 (2.9)	1 (1.1)	94 (7.0)		
1	28 (40.0)	27 (29.7)	435 (32.5)		
2	27 (38.6)	32 (35.2)	516 (38.5)		
3	13 (18.6)	31 (34.1)	294 (22.0)		
Treatment with intravenous thrombolysis (%)	63 (85.1)	79 (85.9)	1086 (77.7)	1.00	0.17
Duration from stroke onset to groin puncture (median [IQR])	235 [173–295]	211 [178–271]	210 [160–270]	0.54	0.15

^aNational Institute of Health Stroke scale (Scores range from 0 to 42, higher scores indicating severe stroke). ^bAlberta Stroke Program Early Computed tomography Score (Scores range from 0 to 10 lower scores indicating more early ischemic changes on baseline NCCT). ^cAssessed at baseline CTA. A score of 0 indicated absent collateral supply to the occluded territory, 1: filling of >0% but ≤50%, 2: filling of >50% but <100%, 3: filling of 100% collateral supply of the occluded territory.

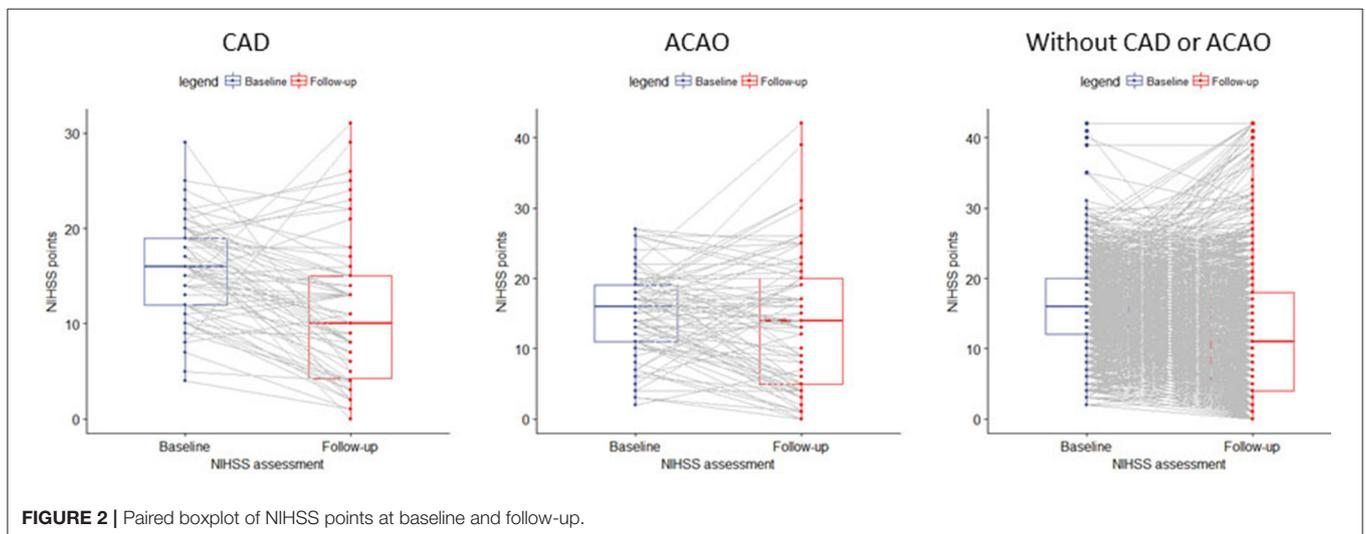

**FIGURE 2** | Paired boxplot of NIHSS points at baseline and follow-up.

patients without CAD or ACAO (median 74 vs. 65 min; p 0.01). Rate of successful reperfusion was significantly lower in patients with CAD (33/70 (47%)) vs. 792/1357 (58%); p 0.08). Among

patients with CAD, progression of ischemic stroke (resp. 12.2% vs. 11.7%; p 1.00) nor symptomatic intracranial hemorrhage (5% vs. 6%; p 1.00) occurred more often than in patients without CAD

TABLE 2 | Clinical, technical and safety outcomes.

	Patients with CAD (n = 74)	Patients with ACAO (n = 92)	Patients without CAD or ACAO (n = 1398)	P-value CAD vs. ACAO	P-value CAD vs. without CAD or ACAO
CLINICAL					
Delta-NIHSS (mean [sd])	-5 (7)	-1 (9)	-4 (8)	0.03	0.62
NIHSS follow up (24–48 h) (median [IQR])	10 [4–15]	14 [5–20]	11 [4–18]	0.10	0.63
mRS score at 90 days (median [IQR]) ^a	2 [2–4]	4 [2–6]	3 [2–6]	0.01	0.01
mRS score at 0–2 at 90 days (%)	36 (51.4)	27 (30.0)	486 (37.3)	0.01	0.02
Mortality within 90 days (%)	8 (11.4)	27 (30.0)	368 (28.2)	0.01	0.01
TECHNICAL					
Duration procedure (median [IQR])	74 [51–99]	80 [57–115]	65 [40–90]	0.35	0.01
New thrombus different vascular territory – no. (%)	4 (22.2)	9 (39.1)	74 (25.6)	0.41	0.97
Successful recanalization (%) ^b	33 (47.1)	38 (46.9)	792 (58.4)	1.00	0.08
SAFETY					
Progression of ischemic stroke (%)	9 (12.2)	15 (16.3)	163 (11.7)	0.60	1.00
Symptomatic intracranial hemorrhage (%) ^c	4 (5.4)	10 (10.9)	83 (5.9)	0.33	1.00

^aModified Rankin scale score was assessed at 90 days after stroke onset. ^bmTICI \geq 2B, score of 0 indicates no perfusion or anterograde flow beyond occlusion site, 1: penetration of contrast but not perfusion, 2A: some perfusion <50% of vascular territory, 2B: substantial perfusion \geq 50%, 3: complete perfusion of vascular territory. ^cClinical deterioration due to intracranial hemorrhage defined by the Heidelberg bleeding classification.

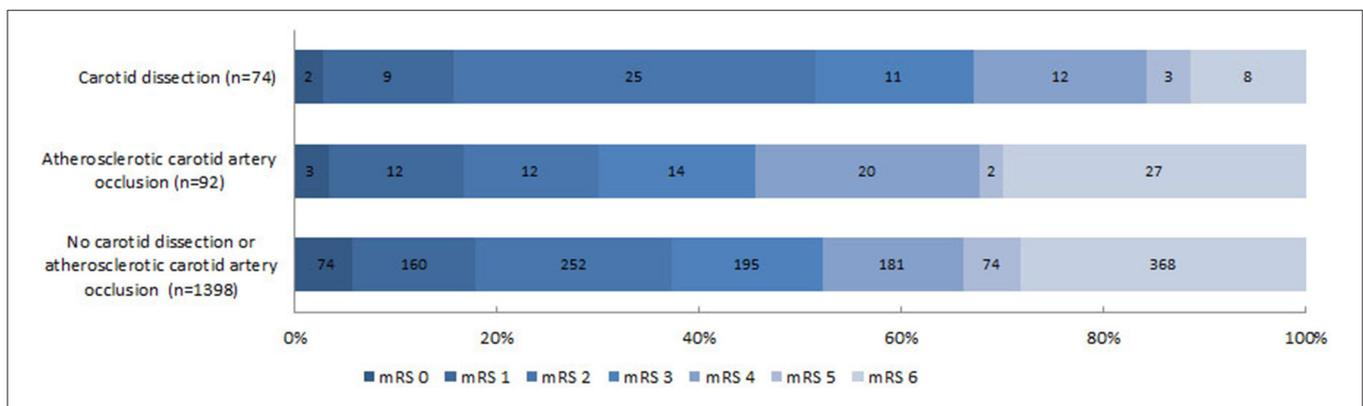

FIGURE 3 | Distribution of the modified Rankin Scale (mRS) score at 90 days. Functional outcomes were statically significant different between patients with carotid artery dissection and with atherosclerotic carotid artery occlusion but also compared to patients without carotid artery dissection or atherosclerotic occlusion (resp. cOR 2.05; 95%CI 1.17–3.57 and cOR 1.60; 95%CI 1.07–2.38). After adjustments for sex, age, stroke severity (NIHSS) at baseline, time from stroke onset to intervention hospital, intravenous thrombolysis, collateral status and location of intracranial occlusion, functional outcome was no longer statistically different (resp. acOR 1.72; 95%CI 0.84–3.50 and acOR 1.00; 95%CI 0.64–1.56).

or ACAO. Impact of reperfusion grade on functional outcome was comparable between patients with CAD and patients without COD (Table 3).

Determinants of Functional Outcome in Patients With CAD

Age (cOR 0.95 [95%CI 0.92–0.99]), baseline NIHSS (cOR 0.90 [95%CI 0.83–0.98]) and collateral status on CTA (cOR 2.20 [95%CI 1.13–4.29]) were significantly associated with a good functional outcome in patients with CAD. (Table 3). However, in multivariable analysis, only collateral status on CTA remained independently associated with good functional outcome (acOR 2.11 [95%CI 1.02–4.36]) (Table 3).

DISCUSSION

In this observational study, neurological improvement after EVT in patients with CAD was significantly larger than in patients with a tandem occlusion due to ACAO, while rates of successful reperfusion were similar. Short term neurological improvement after EVT between patients with CAD and those without CAD or ACAO was of similar magnitude. However, at 3 months follow-up, patients with CAD were significantly more often functionally independent compared than patients without CAD or ACAO. This can be explained by the fact that patients with CAD were younger and had less cardiovascular risk factors. These findings are consistent with a recent systematic review that showed that a large proportion of patients with tandem occlusion due to CAD

achieved functional independency after EVT (18). Furthermore, we observed longer procedural times and lower rates of successful reperfusion in patients with CAD and ACAO. This might reflect the technical challenge of passing the extracranial carotid artery obstruction.

Regarding safety aspects, no differences were found between EVT-treated patients with CAD or without CAD/ACAO. Although passing the intimal tear in a CAD carries the risk of dislodging new emboli, embolization of thrombus to a new vascular territory did not occur more often in the CAD group. Furthermore, the rate of symptomatic ICH was not higher in patients with CAD, despite our finding that CAD patients suffered from larger occlusions (more distal ICA and ICA-T occlusions) and had a lower ASPECTS score at baseline. Our finding that the rate of complications in EVT-treated patients with CAD is not increased, corresponds with previous research (18, 19).

In a recent observational study, patients with CAD were compared to patients with severe stenosis (>90%) or occlusion due to atherosclerotic disease (7). Procedural times were comparable, however, rates of successful reperfusion were lower in our study compared to other cohort studies on endovascular treatment in clinical practice (20, 21). This finding might be explained by our core laboratory assessment which reduces overestimation due to operator bias (22, 23). Also, multiple retrospective studies on EVT-treated patients with CAD, showed comparable results regarding outcomes and safety aspects (19, 24, 25).

TABLE 3 | Univariable and multivariable analysis of functional outcome in EVT-treated patients with CAD.

	Univariable		Multivariable	
	cOR	95%CI	acOR	95%CI
Sex (male)	0.51	0.20–1.30	0.49	0.18–1.36
Age	0.95	0.92–0.99	0.98	0.93–1.02
Stroke severity (NIHSS) at baseline	0.90	0.82–0.98	0.91	0.83–1.01
Time from stroke onset to groin puncture	1.00	0.99–1.01	1.00	0.99–1.01
Intravenous thrombolysis	2.38	0.74–7.67	3.39	0.94–12.19
Collateral status	2.17	1.20–3.90	2.11	1.02–4.36
Location of intracranial occlusion	1.09	0.66–1.79	0.81	0.47–1.39

cOR, common odds ratio; acOR, adjusted common odds ratio; 95%CI, 95% confidence interval.

TABLE 4 | Proportions of functional independence stratified by reperfusion grades.

	Patients with CAD (n = 74)		Patient with ACAO (n = 92)		Patients without CAD or ACAO (n = 1,398)	
	N (%)	mRS 0–2 (%)	N (%)	mRS 0–2 (%)	N (%)	mRS 0–2 (%)
mTICI-score*						
0–1	15	4 (19)	20	2 (10)	266	41 (15)
2a	19	11 (58)	22	7 (32)	272	81 (30)
2b–3	32	19 (59)	47	15 (32)	729	348 (48)
cOR (95%CI)	1.35 (1.02–1.78)		1.34(1.18–1.66)		1.36(1.28–1.44)	

*Score of 0 indicates no perfusion or anterograde flow beyond occlusion site, 1: penetration of contrast but not perfusion, 2A: some perfusion <50% of vascular territory, 2B: substantial perfusion ≥50, 3: complete perfusion of vascular territory.

Several limitations of our study need to be addressed. Firstly, we could not evaluate the effectiveness of EVT due to the absence of an untreated control group in our observational study. A pooled analysis of patient-level data of larger EVT trials would be possible, however, only two trials (MR CLEAN and REVASCAT) allowed for inclusion of patients with CAD (10, 26). Performing a randomized controlled trial would be best to determine whether EVT is effective compared to no EVT. This may not be feasible in light of the low number of patients with an intracranial occlusion in combination with a CAD. Furthermore, despite extracranial tandem lesions, intracranial occlusions are nowadays routinely treated in daily practice based on previous results (5, 27). Our results confirm that this is a reasonable policy. Secondly, we performed an observational multicenter study. Selection of patients and treatment strategy may vary between intervention centers, introducing selection bias. We tried to minimize this bias by adjusting for prognostic factors in multivariable analyses, and by comparing different groups of patients. Thirdly, due to the retrospective design of our study, we were not able to perform additional analyses on the technical management of tandem lesions. This data would be of interest as there is an ongoing debate whether a diseased ICA should be treated or left alone during EVT. In addition, recent literature, suggests that the treatment of the intracranial occlusion should have priority over possible treatment of the affected ICA (28–31). Fourthly, the long-term follow-up was no longer than 3 months in the MR CLEAN Registry. Therefore, we were not able to assess the occurrence of recurrent strokes over a longer time period.

We observed that EVT in patients with ipsilateral CAD are technically more challenging due to the additional obstruction of extracranial carotid artery. However, neurological improvement at short term is not different from patients without CAD or ACAO and suggests a comparable treatment effect. At follow-up, the chances of gaining functional independence are even larger in patients with CAD compared to patients without CAD or ACAO, likely because patients with CAD are younger, healthier, and are burdened less with atherosclerotic and cardiac disease.

In summary, EVT in patients with intracranial LVO due to CAD results in neurological improvement comparable to patients without tandem occlusion. Therefore, carotid artery dissection by itself should not be a contraindication for endovascular treatment in stroke patients with intracranial large vessel occlusion. Although more challenging endovascular procedures are to be suspected in both patients with CAD or ACAO, accurate

distinction between CAD and ACAO might influence clinical decision making as better clinical outcome can be expected in patients with CAD.

ETHICS STATEMENT

The MR CLEAN trial was carried out in accordance with the recommendations of Medical Ethics Committee and Research Board of Erasmus MC University Medical Center with written informed consent from all subjects. All subjects gave written informed consent in accordance with the Declaration of Helsinki. The protocol was approved by the ethics committee of the Erasmus MC, Rotterdam, the Netherlands (MEC-2014-235). For the MR CLEAN Registry, the central medical ethics committee of the Erasmus Medical Center Rotterdam, the Netherlands, evaluated the study protocol and granted permission to carry out the study as a registry.

AUTHOR CONTRIBUTIONS

KC contributed to the study design, drafting the manuscript and figures, and performed statistical analysis. RG, PvD, and BE contributed to the data acquisition and drafting the manuscript. MU, RvO, and WvZ contributed to the study design and drafting the manuscript. DD and AvdL

contributed to the conception and study design, interpretation of data, and drafting the manuscript. AvE contributed to the conception and the study design, contributed to the data acquisition, and drafting the manuscript. All authors contributed to manuscript revision, read and approved the submitted version.

FUNDING

The MR CLEAN Registry was partly funded by TWIN Foundation, Erasmus MC University Medical Center, Maastricht University Medical Center and Academic Medical Center Amsterdam. Erasmus MC received funds from Stryker® by DD, AvdL, and Bracco Imaging® by DD. MUMC received funds from Stryker® and Codman® for consultations by WZ. The MR CLEAN trial was partly funded by the Dutch Heart Foundation and by unrestricted grants from AngioCare BV, Medtronic/Covidien/EV3®, MEDAC GmbH/LAMEPRO, Penumbra Inc., Stryker®, and Top Medical/Concentric.

SUPPLEMENTARY MATERIAL

The Supplementary Material for this article can be found online at: <https://www.frontiersin.org/articles/10.3389/fneur.2019.00102/full#supplementary-material>

REFERENCES

- Thiele BL, Young JV, Chikos PM, Hirsch JH, Strandness DE, Jr. Correlation of arteriographic findings and symptoms in cerebrovascular disease. *Neurology* (1980) 30:1041–6.
- Dziewas R, Konrad C, Drager B, Evers S, Besselmann M, Ludemann P, et al. Cervical artery dissection—clinical features, risk factors, therapy and outcome in 126 patients. *J Neurol*. (2003) 250:1179–84. doi: 10.1007/s00415-003-0174-5
- Bejot Y, Daubail B, Debette S, Durier J, Giroud M. Incidence and outcome of cerebrovascular events related to cervical artery dissection: the Dijon Stroke Registry. *Int J Stroke* (2014) 9:879–82. doi: 10.1111/ijss.12154
- Mattioni A, Cenciarelli S, Biessels G, van Seeters T, Algra A, Ricci S. Prevalence of intracranial large artery stenosis and occlusion in patients with acute ischaemic stroke or TIA. *Neurol Sci*. (2014) 35:349–55. doi: 10.1007/s10072-013-1516-4
- Goyal M, Menon BK, van Zwam WH, Dippel DW, Mitchell PJ, Demchuk AM, et al. Endovascular thrombectomy after large-vessel ischaemic stroke: a meta-analysis of individual patient data from five randomised trials. *Lancet*. (2016) 387:1723–31. doi: 10.1016/S0140-6736(16)00163-X
- Berkhemer OA, Borst J, Kappelhof M, Yoo AJ, van den Berg LA, Fransen PSS, et al. Extracranial carotid disease and effect of intra-arterial treatment in patients with proximal anterior circulation stroke in MR CLEAN. *Ann Intern Med*. (2017) 166:867–75. doi: 10.7326/M16-1536
- Gory B, Piotin M, Haussen DC, Steglich-Arnholm H, Holtmannspotter M, Labreuche J, et al. Thrombectomy in acute stroke with tandem occlusions from dissection versus atherosclerotic cause. *Stroke* (2017) 48:3145–8. doi: 10.1161/STROKEAHA.117.018264
- Powers WJ, Rabinstein AA, Ackerson T, Adeoye OM, Bambakidis NC, Becker K, et al. 2018 Guidelines for the early management of patients with acute ischemic stroke: a guideline for healthcare professionals from the American Heart Association/American Stroke Association. *Stroke* (2018) 49:e46–110. doi: 10.1161/STR.0000000000000158
- Droste DW, Junker K, Stogbauer F, Lowens S, Besselmann M, Braun B, et al. Clinically silent circulating microemboli in 20 patients with carotid or vertebral artery dissection. *Cerebrovasc Dis*. (2001) 12:181–5. doi: 10.1159/000047701
- Berkhemer OA, Fransen PS, Beumer D, van den Berg LA, Lingsma HF, Yoo AJ, et al. A randomized trial of intraarterial treatment for acute ischemic stroke. *N Engl J Med*. (2015) 372:11–20. doi: 10.1056/NEJMoa1411587
- Jansen IGH, Mulder M, Goldhoorn RB, investigators MCR. Endovascular treatment for acute ischaemic stroke in routine clinical practice: prospective, observational cohort study (MR CLEAN Registry). *BMJ* (2018) 360:k949. doi: 10.1136/bmj.k949
- Barber PA, Demchuk AM, Zhang J, Buchan AM. Validity and reliability of a quantitative computed tomography score in predicting outcome of hyperacute stroke before thrombolytic therapy. ASPECTS Study Group. Alberta stroke programme early CT score. *Lancet* (2000) 355:1670–4. doi: 10.1016/S0140-6736(00)02237-6
- Tan IY, Demchuk AM, Hopyan J, Zhang L, Gladstone D, Wong K, et al. CT angiography clot burden score and collateral score: correlation with clinical and radiologic outcomes in acute middle cerebral artery infarct. *Am J Neuroradiol*. (2009) 30:525–31. doi: 10.3174/ajnr.A1408
- Zaidat OO, Yoo AJ, Khatri P, Tomsick TA, von Kummer R, Saver JL, et al. Recommendations on angiographic revascularization grading standards for acute ischemic stroke: a consensus statement. *Stroke* (2013) 44:2650–63. doi: 10.1161/STROKEAHA.113.001972
- von Kummer R, Broderick JB, Campbell BC, Demchuk A, Goyal M, Hill MD, et al. The Heidelberg bleeding classification: classification of bleeding events after ischemic stroke and reperfusion therapy. *Stroke* (2015) 46:2981–6. doi: 10.1161/STROKEAHA.115.010049
- Moons KG, Donders RA, Stijnen T, Harrell FE, Jr. Using the outcome for imputation of missing predictor values was preferred. *J Clin Epidemiol*. (2006) 59:1092–101. doi: 10.1016/j.jclinepi.2006.01.009
- Saver JL. Novel end point analytic techniques and interpreting shifts across the entire range of outcome scales in acute stroke trials. *Stroke*. (2007) 38:3055–62. doi: 10.1161/STROKEAHA.107.488536
- Hoving JW, Marquering HA, Majoie C. Endovascular treatment in patients with carotid artery dissection and intracranial occlusion: a systematic

- review. *Neuroradiology* (2017) 59:641–7. doi: 10.1007/s00234-017-1850-y
19. Marnat G, Mourand I, Eker O, Machi P, Arquizan C, Riquelme C, et al. Endovascular Management of tandem occlusion stroke related to internal carotid artery dissection using a distal to proximal approach: insight from the RECAST study. *Am J Neuroradiol.* (2016) 37:1281–8. doi: 10.3174/ajnr.A4752
 20. Mueller-Kronast NH, Zaidat OO, Froehler MT, Jahan R, Aziz-Sultan MA, Klucznik RP, et al. Systematic evaluation of patients treated with neurothrombectomy devices for acute ischemic stroke: primary results of the STRATIS registry. *Stroke* (2017) 48:2760–8. doi: 10.1161/STROKEAHA.117.016456
 21. Volny O, Krajina A, Belaskova S, Bar M, Cimflova P, Herzig R, et al. Mechanical thrombectomy performs similarly in real world practice: a 2016 nationwide study from the Czech Republic. *J Neurointerv Surg.* (2018) 10:741–5. doi: 10.1136/neurintsurg-2017-013534
 22. Fahed R, Ben Maacha M, Ducroux C, Khoury N, Blanc R, Piotin M, et al. Agreement between core laboratory and study investigators for imaging scores in a thrombectomy trial. *J Neurointerv Surg.* (2018) 10:e30. doi: 10.1136/neurintsurg-2018-013867
 23. Zhang G, Treurniet KM, Jansen IGH, Emmer BJ, van den Berg R, Marquering HA, et al. Operator vs. core lab adjudication of reperfusion after endovascular treatment of acute ischemic stroke. *Stroke* (2018) 49:2376–82. doi: 10.1161/STROKEAHA.118.022031
 24. Haussen DC, Jadhav A, Jovin T, Grossberg JA, Grigoryan M, Nahab F, et al. Endovascular management vs. intravenous thrombolysis for acute stroke secondary to carotid artery dissection: local experience and systematic review. *Neurosurgery.* (2016) 78:709–16. doi: 10.1227/NEU.0000000000001072
 25. Kurre W, Bansemir K, Aguilar Perez M, Martinez Moreno R, Schmid E, Bazner H, et al. Endovascular treatment of acute internal carotid artery dissections: technical considerations, clinical and angiographic outcome. *Neuroradiology* (2016) 58:1167–79. doi: 10.1007/s00234-016-1757-z
 26. Jovin TG, Chamorro A, Cobo E, de Miquel MA, Molina CA, Rovira A, et al. Thrombectomy within 8 hours after symptom onset in ischemic stroke. *N Engl J Med.* (2015) 372:2296–306. doi: 10.1056/NEJMoa1503780
 27. Berkhemer O, van der Lugt A. Extracranial carotid disease and effect of intra-arterial treatment in patients with proximal anterior circulation stroke. *Ann Intern Med.* (2018) 168:83–4. doi: 10.7326/L17-0493
 28. Mbabuie N, Gassie K, Brown B, Miller DA, Tawk RG. Revascularization of tandem occlusions in acute ischemic stroke: review of the literature and illustrative case. *Neurosurg Focus.* (2017) 42:E15. doi: 10.3171/2017.1.FOCUS16521
 29. Maus V, Borggrefe J, Behme D, Kabbasch C, Abdullayev N, Barnikol UB, et al. Order of treatment matters in ischemic stroke: mechanical thrombectomy first, then carotid artery stenting for tandem lesions of the anterior circulation. *Cerebrovasc Dis.* (2018) 46:59–65. doi: 10.1159/000492158
 30. Lockau H, Liebig T, Henning T, Neuschmelting V, Stetefeld H, Kabbasch C, et al. Mechanical thrombectomy in tandem occlusion: procedural considerations and clinical results. *Neuroradiology* (2015) 57:589–98. doi: 10.1007/s00234-014-1465-5
 31. Wilson MP, Murad MH, Krings T, Pereira VM, O'Kelly C, Rempel J, et al. Management of tandem occlusions in acute ischemic stroke - intracranial versus extracranial first and extracranial stenting versus angioplasty alone: a systematic review and meta-analysis. *J Neurointerv Surg.* (2018) 10:721–8. doi: 10.1136/neurintsurg-2017-013707

Conflict of Interest Statement: The authors declare that the research was conducted in the absence of any commercial or financial relationships that could be construed as a potential conflict of interest.

Copyright © 2019 Compagne, Goldhoorn, Uyttenboogaart, van Oostenbrugge, van Zwam, van Doormaal, Dippel, van der Lugt, Emmer, van Es and the MR CLEAN investigators. This is an open-access article distributed under the terms of the Creative Commons Attribution License (CC BY). The use, distribution or reproduction in other forums is permitted, provided the original author(s) and the copyright owner(s) are credited and that the original publication in this journal is cited, in accordance with accepted academic practice. No use, distribution or reproduction is permitted which does not comply with these terms.